

Case Report

Compartment Syndrome following *Bothrops* Snakebite Leads to Decompressive Fasciotomies

Murilo Sérgio Valente-Aguiar ^{1,2} Bruno Gonçalves da Costa e Silva ³
Teresa Magalhães,^{1,4} and Ricardo Jorge Dinis-Oliveira ^{1,4,5}

¹Department of Public Health and Forensic Sciences, and Medical Education, Faculty of Medicine, University of Porto, Porto, Portugal

²Legal Medical Institute of Porto Velho, Civil Police of the State of Rondônia, Porto Velho, Rondônia, Brazil

³Center for Tropical Medicine (CEMETRON), Porto Velho, Rondônia, Brazil

⁴IINFACS-Institute of Research and Advanced Training in Health Sciences and Technologies, Department of Sciences, University Institute of Health Sciences (IUCS), CESPU, CRL, Gandra, Portugal

⁵UCIBIO-REQUIMTE, Laboratory of Toxicology, Department of Biological Sciences, Faculty of Pharmacy, University of Porto, Porto, Portugal

Correspondence should be addressed to Murilo Sérgio Valente-Aguiar; up201707626@med.up.pt and Ricardo Jorge Dinis-Oliveira; ricardinis@med.up.pt

Received 19 September 2018; Revised 16 January 2019; Accepted 18 February 2019; Published 4 March 2019

Academic Editor: Bruno Megarbane

Copyright © 2019 Murilo Sérgio Valente-Aguiar et al. This is an open access article distributed under the Creative Commons Attribution License, which permits unrestricted use, distribution, and reproduction in any medium, provided the original work is properly cited.

Snakebite envenoming is a neglected tropical disease with relevant morbidity and mortality. In this report, we illustrate the clinical course of a suspected *Bothrops* snakebite envenoming of a patient that evidenced severe pain, edema, pallor, regional lymphadenopathy, ecchymosis, myonecrosis, and bullous erythema in the right lower limb, specially around the fang marks. The clinical course progressed to compartment syndrome followed with decompressive fasciotomies to reduce pressure within the affected compartment.

1. Introduction

Venomous and nonvenomous snakes are worldwide distributed, especially in tropical and subtropical warmer climates since are ectothermic. According to the World Health Organization, snakebite envenoming is a neglected tropical disease representing a public health concern with relevant morbidity and mortality in the developing countries [1–3]. Lance-headed pit vipers (*Bothrops* species) that belong to the family Viperidae are responsible for most of the snake envenoming accidents in Brazil [4]. In this report, we illustrate the clinical course of the *Bothrops* snakebite that progressed to compartment syndrome followed with decompressive fasciotomies to reduce pressure within the affected compartment. Very few case reports have reported postsnakebite compartment syndrome [5–9].

2. Case Report

A 28-year-old man sought medical attention reporting that he had been bitten by the snake *Bothrops jararaca*. He presented only pain and a punctate wound on the lateral aspect of the middle third of the right leg and without other signs (Figure 1). Because it was not a characteristic snakebite lesion and a thorn sting was suspected, symptomatic treatment was performed. The physician did not value the patient report, and he was then discharged with analgesics. The victim returned to the health unit 5 days after the accident, complaining of severe pain, edema, pallor, regional lymphadenopathy, bruising ecchymosis, myonecrosis, and bullous erythema in the right lower limb, specially around the fang marks (Figure 1). All other clinical data evaluated during the physical examination were normal. At this second

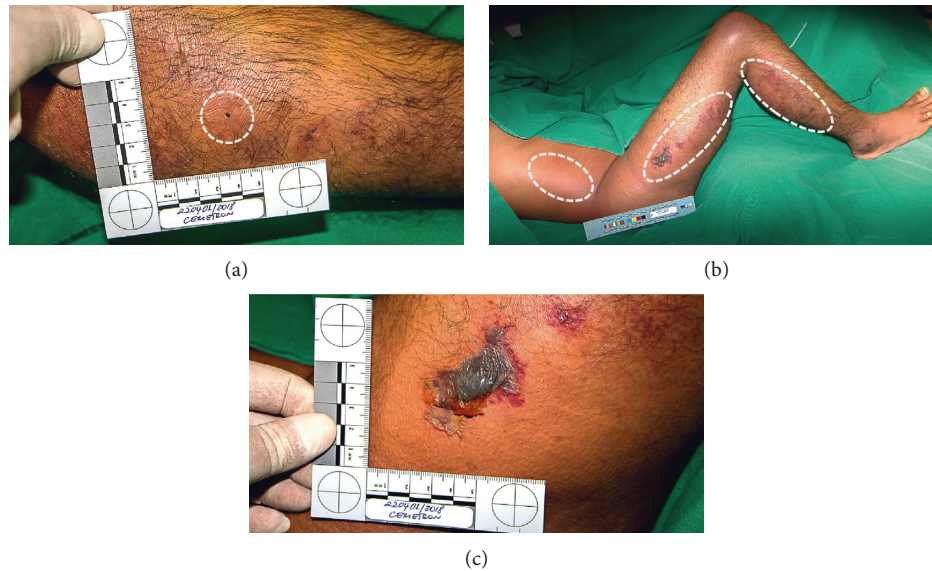

FIGURE 1: *Bothrops jararaca* (family Viperidae) snakebite on the right leg. (a) Venom entrance. (b, c) Swelling, blistering, and hemorrhage.

admission, white cell count was normal ($4.7 \times 10^9/\text{L}$) but then leukocytosis developed in the second day ($14.7 \times 10^9/\text{L}$) and persisted for approximately 8 days. Creatine kinase levels were very high ($3.006 \text{ IU} \times 10^3/\text{L}$) at the admission and then begun to decrease during hospital treatment, suggesting recovering of rhabdomyolysis. Thrombocytopenia ($54.300 \times 10^9/\text{L}$ being the lowest registered value); coagulopathy; increase of C-reactive protein (445.28 mg/dL being the highest registered value); sedimentation rate of erythrocyte, γ -glutamyltransferase, and lactate dehydrogenase; and a slight alteration in liver transaminase levels were also registered. Acute kidney injury was not observed; creatinine levels were within the normal limits, and serum urea levels were increased (ranging from 60–110 mg/dL during the first 4 days after admission), suggesting in this case increased protein catabolism caused by skeletal muscle injury. He was then treated with 10 vials of antiothropic serum and then 20 vials of a polyvalent antiothropic laquetic antivenin serum. Nevertheless, he progressed to compartment syndrome and required decompressive fasciotomies, aiming to reduce pressure within the affected compartment in order to prevent irreversible sequelae (Figure 2). The victim underwent analgesia with opioids and antibiotic therapy first with ampicillin and sulbactam (for 8 days) and subsequently imipenem with cilastatin and vancomycin (for 21 days) according to the ongoing protocol to control nosocomial infections. He was discharged 71 days after the accident.

3. Commentary

Although very uncommon and rarely described with a reported incidence below 6.6% [10], compartment syndrome is a dangerous complication of envenoming by *Bothrops* species leading to myonecrosis, neuropathy, limb amputation, and death, especially if the bite occurred on bare skin, snake's fangs (i.e., modified teeth located in the frontal region of the maxillary bones and connected via a duct to a venom gland)

penetrate subfascial compartment, and treatment is delayed [11–14]. In contrast to compartment syndrome pathophysiology as a consequence of trauma, which primarily results from an increased pressure within the affected area, venom-induced compartment syndrome probably involves a direct cytotoxic effect of venom on tissues and a reduced perfusion pressure [11]. In our case, the snake was not captured for identification but is most probably *Bothrops jararaca*, which is the most abundant and clinically relevant species in Brazil [15, 16].

Local toxic effects are mainly due to the action of venom toxins, namely [17, 18], (i) metalloproteinases that hydrolyze key components of the basement membrane of capillaries, particularly type IV collagen, causing weakening of the mechanical stability of microvessels leading to hemorrhage; (ii) phospholipases A_2 which bind to and disrupt the integrity of the plasma membrane of muscle fibers leading to myonecrosis; and (iii) hyaluronidases that cause extracellular matrix degradation. Besides local effects, venom of *Bothrops* species may also be systemically distributed through the lymphatic system and blood vessels causing systemic alterations, namely, hemorrhage, coagulopathies, acute kidney injury, and neurotoxicity that may progress to respiratory failure and cardiovascular shock [1, 19].

Finally, it is important to highlight that snake venoms are a highly complex protein mixture [20], resulting in a variable biochemical and toxicological profile that determines a wide range of local and systemic clinical signs and symptoms resulting in a challenging diagnosis [1]. After snakebite, the rapid and accurate diagnosis is imperative, and the continuous monitoring of subfascial pressures may be useful in the diagnosis and monitoring of compartment syndrome in order to reduce the risk of soft tissue necrosis and permanent disability [8, 21]. Indeed, it should be remembered that many patients may remain asymptomatic, and compartment syndrome may only develop hours to several days after snakebite, and therefore, the patient should not be discharged without being referred to continuous supervision [22]. Particularly

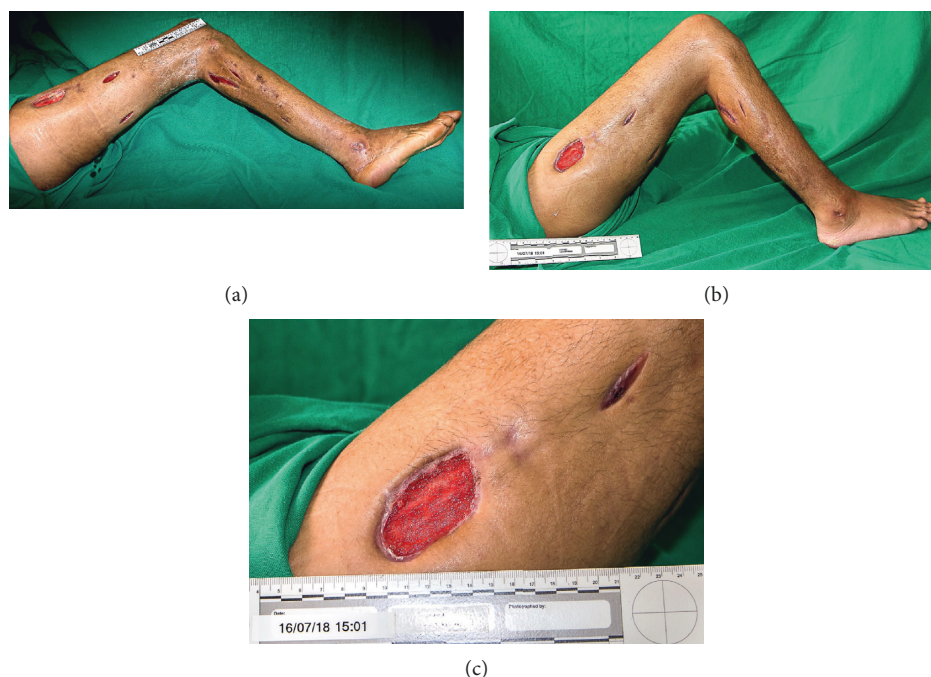

FIGURE 2: Compartment syndrome and required decompressive fasciotomies to reduce pressure within the affected compartment.

interesting would be the identification of risk factors that combined with clinical presentation could help predict compartment syndrome when patients arrive at the emergency room. Increased levels of white blood cells, probably due to venom proteins and cytokine-induced leukocytosis, and increased activity of aspartate aminotransferase as a consequence of acute hemolysis and necrosis of skeletal muscle are particularly promising predictors [8, 10]. Moreover, surgical decompression of compartment syndrome is most effective and results in fewer complications if it occurs within a “golden period” of 8 to 12 hours postonset and if intracompartment pressure is above 50–55 mmHg [11–14].

Conflicts of Interest

The authors have no relevant affiliations or financial involvement with any organization or entity with a financial interest in or financial conflict with the subject matter or materials discussed in the manuscript. This includes employment, consultancies, honoraria, stock ownership or options, expert testimony, grants or patents received or pending, or royalties.

References

- [1] J. M. Gutiérrez, J. J. Calvete, A. G. Habib, R. A. Harrison, D. J. Williams, and D. A. Warrell, “Snakebite envenoming,” *Nature Reviews Disease Primers*, vol. 3, p. 17079, 2017.
- [2] H. de Silva, A. Kasturiratne, A. Pathmeswaran, and D. Laloo, “Snakebite: the true disease burden has yet to be determined,” *Ceylon Medical Journal*, vol. 58, no. 3, pp. 93–95, 2013.
- [3] A. Kasturiratne, A. R. Wickremasinghe, N. de Silva et al., “The global burden of snakebite: a literature analysis and modelling based on regional estimates of envenoming and deaths,” *PLoS Medicine*, vol. 5, no. 11, p. 218, 2008.
- [4] F. N. Oliveira, M. T. Brito, I. C. O. d. Moraes, S. M. L. Fook, and H. N. d. Albuquerque, “Accidents caused by *Bothrops* and *Bothropoides* in the state of Paraíba: epidemiological and clinical aspects,” *Revista da Sociedade Brasileira de Medicina Tropical*, vol. 43, no. 6, pp. 662–667, 2010.
- [5] D. J. Barton, R. T. Marino, and A. F. Pizon, “Multimodal analgesia in crotalid snakebite envenomation: a novel use of femoral nerve block,” *American Journal of Emergency Medicine*, vol. 36, no. 12, pp. 23401–23402, 2018.
- [6] T. El Zahran, Z. Kazzi, A. A. Chehadeh, R. Sadek, and M. J. El Sayed, “Snakebites in Lebanon: a descriptive study of snakebite victims treated at a tertiary care center in Beirut, Lebanon,” *Journal of Emergencies, Trauma, and Shock*, vol. 11, no. 2, pp. 119–124, 2018.
- [7] Y.-C. Mao, P.-Y. Liu, L.-C. Chiang et al., “Naja atra snakebite in Taiwan,” *Clinical Toxicology*, vol. 56, no. 4, pp. 273–280, 2018.
- [8] S. Takeda, M. Tatebe, A. Sakai, and H. Hirata, “Two cases of unidentified acute compartment syndrome,” *BMJ Case Report*, vol. 2018, 2018.
- [9] R. C. Tincu, Z. Ghiorghiu, D. Tomescu, and R. A. Macovei, “The compartment syndrome associated with deep vein thrombosis due to rattlesnake bite: a case report,” *Balkan Medical Journal*, vol. 34, pp. 367–370, 2017.
- [10] C. P. Hsu, J. F. Chuang, Y. P. Hsu et al., “Predictors of the development of post-snakebite compartment syndrome,” *Scandinavian Journal of Trauma, Resuscitation and Emergency Medicine*, vol. 23, no. 1, p. 97, 2015.
- [11] E. L. Hall, “Role of surgical intervention in the management of crotaline snake envenomation,” *Annals of Emergency Medicine*, vol. 37, no. 2, pp. 175–180, 2001.
- [12] R. C. Dart, “Can steel heal a compartment syndrome caused by rattlesnake venom?,” *Annals of Emergency Medicine*, vol. 44, no. 2, pp. 105–107, 2004.
- [13] D. L. Sr. Hardy and K. R. Zamudio, “Compartment syndrome, fasciotomy, and neuropathy after a rattlesnake envenomation: aspects of monitoring and diagnosis,” *Wilderness and Environmental Medicine*, vol. 17, no. 1, pp. 36–40, 2006.

- [14] F. Bucaretychi, E. M. d. Capitani, S. Hyslop et al., "Compartment syndrome after *Bothrops jararaca* snakebite: monitoring, treatment, and outcome," *Clinical Toxicology*, vol. 48, no. 1, pp. 57–60, 2010.
- [15] A. da Silva Souza, J. de Almeida Gonçalves Sachett, J. A. Alcântara et al., "Snakebites as cause of deaths in the Western Brazilian Amazon: why and who dies? Deaths from snakebites in the Amazon," *Toxicon*, vol. 145, pp. 15–24, 2018.
- [16] K. R. P. S. Roriz, K. D. Zaqueo, S. S. Setubal et al., "Epidemiological study of snakebite cases in Brazilian Western Amazonia," *Revista da Sociedade Brasileira de Medicina Tropical*, vol. 51, no. 3, pp. 338–346, 2018.
- [17] T. Escalante, A. Rucavado, J. W. Fox, and J. M. Gutiérrez, "Key events in microvascular damage induced by snake venom hemorrhagic metalloproteinases," *Journal of Proteomics*, vol. 74, no. 9, pp. 1781–1794, 2011.
- [18] C. Montecucco, J. M. Gutiérrez, and B. Lomonte, "Cellular pathology induced by snake venom phospholipase A2 myotoxins and neurotoxins: common aspects of their mechanisms of action," *Cellular and Molecular Life Sciences*, vol. 65, no. 18, pp. 2897–2912, 2008.
- [19] R. Otero-Patiño, "Epidemiological, clinical and therapeutic aspects of *Bothrops asper* bites," *Toxicon*, vol. 54, no. 7, pp. 998–1011, 2009.
- [20] J. J. Calvete, "Proteomic tools against the neglected pathology of snake bite envenoming," *Expert Review of Proteomics*, vol. 8, no. 6, pp. 739–758, 2011.
- [21] A. G. Via, F. Oliva, M. Spoliti, and N. Maffulli, "Acute compartment syndrome," *Muscles, Ligaments and Tendons Journal*, vol. 5, pp. 18–22, 2015.
- [22] J. M. Alkaabi, M. Al Neyadi, F. Al Darei, M. Al Mazrooei, J. Al Yazedi, and A. M. Abdulle, "Terrestrial snakebites in the South East of the Arabian Peninsula: patient characteristics, clinical presentations, and management," *PLoS One*, vol. 6, no. 9, Article ID e24637, 2011.

